NETHULA RAJESHWARI 15/11/2022 10:07:36

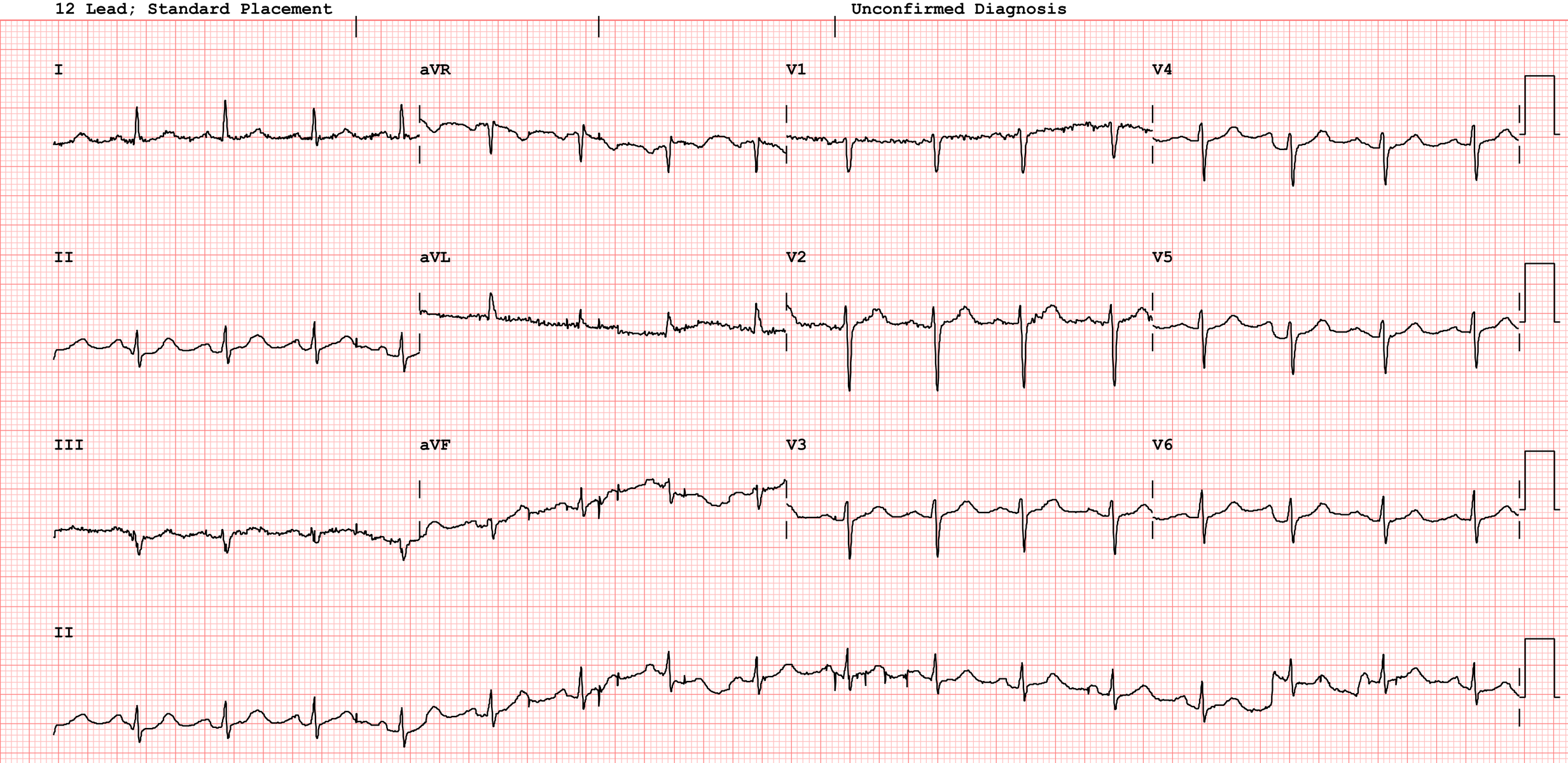
40 Years Female SRINIVASA HEART CENTRE,HNK,WGL.

Rate	99	. SINUS RHYTHM.....normal P axis, V-rate 50- 99
RR	606	. ABNORMAL R-WAVE PROGRESSION, LATE TRANSITION.....QRS area<0 in V5/V6
PR	179	. BASELINE WANDER IN LEAD(S) II,III,aVR,aVL,aVF,V5
QRSD	81	
QT	327	
QTcB	420	
QTcF	386	
--AXIS--		
P	55	
QRS	1	
T	56	

- OTHERWISE NORMAL ECG -

12 Lead; Standard Placement

Unconfirmed Diagnosis



Device: Speed: 25 mm/sec Limb: 10 mm/mV Chest: 10.0 mm/mV F 60~ 0.15-150 Hz 100B CL P?